# Zika Virus Infection after Travel to Tahiti, December 2013

## Technical Appendix



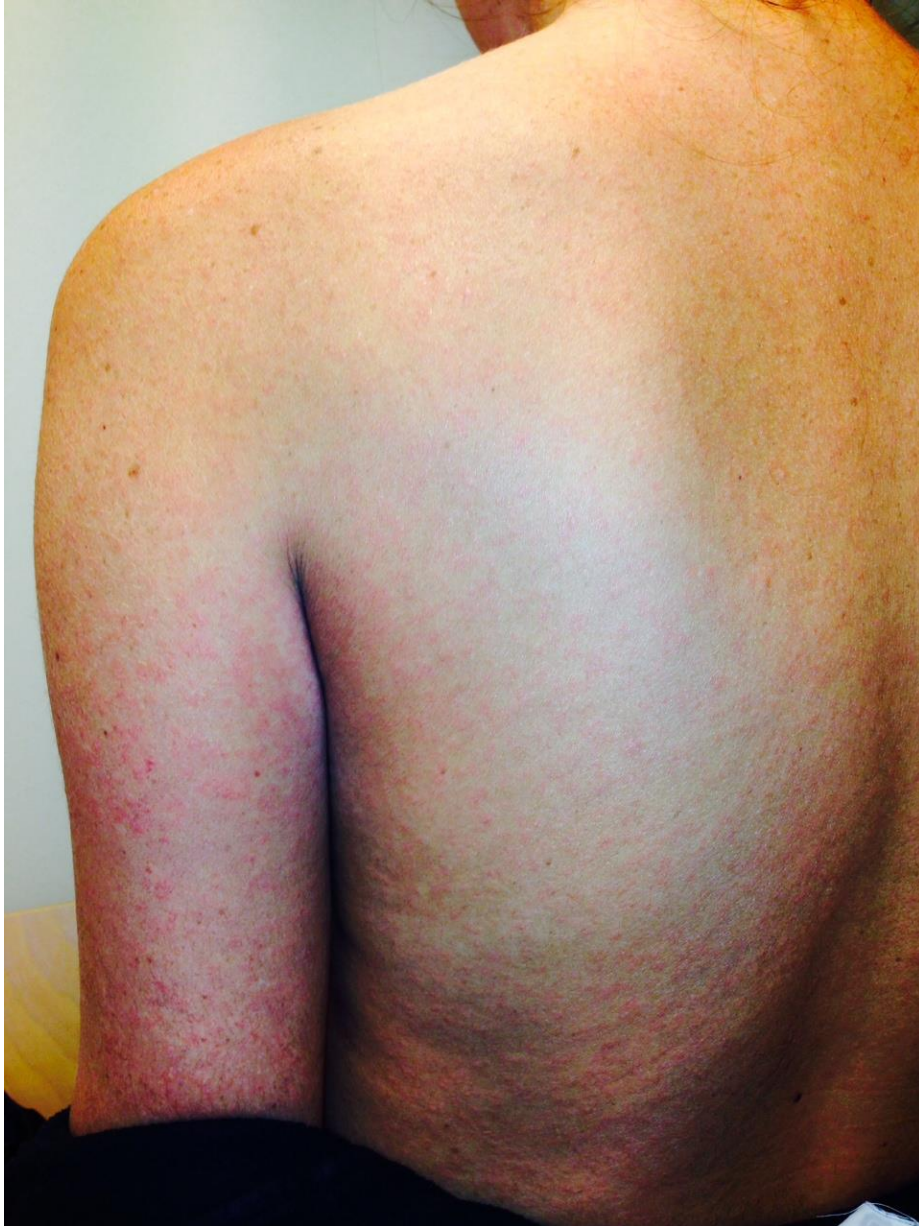

Technical Appendix legend. Maculopapular rash on the trunk and extremities of a patient with Zika virus infection imported from Tahiti, French Polynesia, December 2013.